

Conservative Management of Congenital Eversion of the Upper Lid in a Nigerian Child

C.O. Omolase, O.T. Ogunleye, B.O. Omolase, A. Ogedengbe

Pak J Ophthalmol 2013, Vol. 29 No. 3

In PJO Vol. 28; Issue 4; 2012 the fig 1 was replicate in fig 2. The corrected figures are given below.



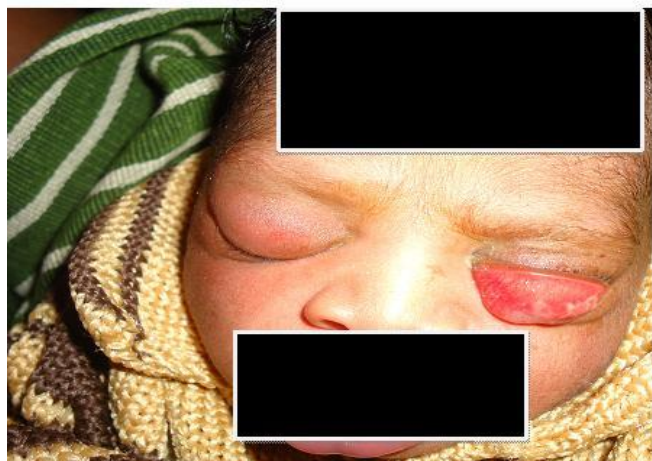

Fig. 1: Congenital upper eye lid eversion before commencement of management

Author's Affiliation

Dr. C. O. Omolase
Department of Ophthalmology
Federal Medical Centre, Owo
Ondo State, Nigeria

Dr. O. T. Ogunleye
Department of Ophthalmology
Federal Medical Centre, Owo
Ondo State, Nigeria

Dr. B. O. Omolase
Department of Ophthalmology
Federal Medical Centre, Owo
Ondo State, Nigeria

Dr. A. Ogedengbe
Department of Family Medicine
Federal Medical Centre, Owo
Ondo State, Nigeria



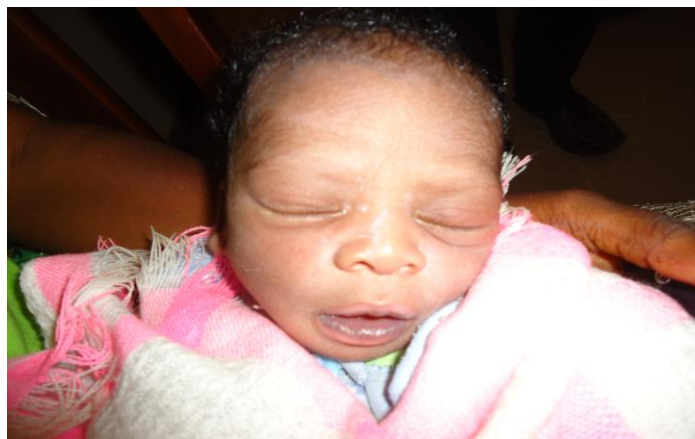

Fig. 2: Normal eyelids 4 days after treatment